

Case	Age	Sex	Occupation	Duration of illness	Site of lesion	Pathological changes	Microscopic findings	Diagnosis
1	25	M	Teacher	10 years	Brain	Chronic	Microscopic	Alzheimer's disease
2	65	F	Homemaker	5 years	Brain	Chronic	Microscopic	Alzheimer's disease
3	75	M	Retired	15 years	Brain	Chronic	Microscopic	Alzheimer's disease
4	85	F	Widow	20 years	Brain	Chronic	Microscopic	Alzheimer's disease
5	95	M	Widow	25 years	Brain	Chronic	Microscopic	Alzheimer's disease

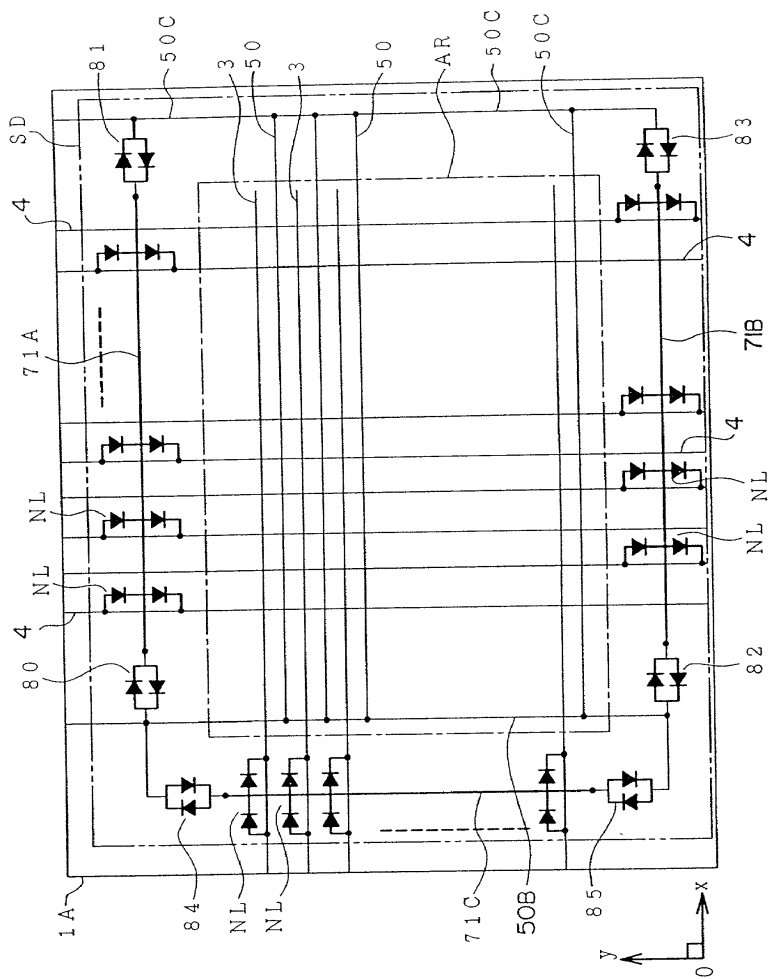

FIG. 2

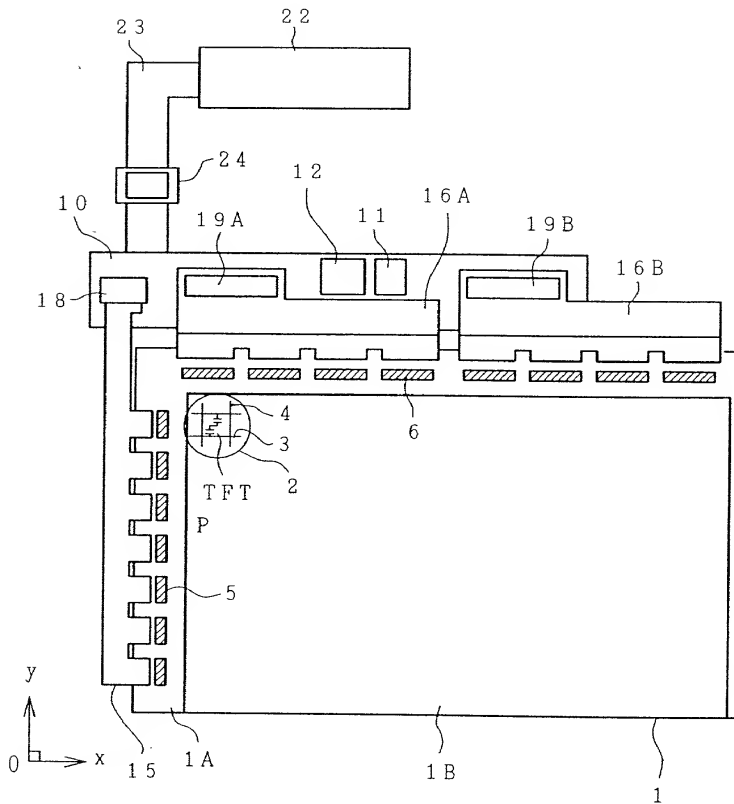

FIG. 3

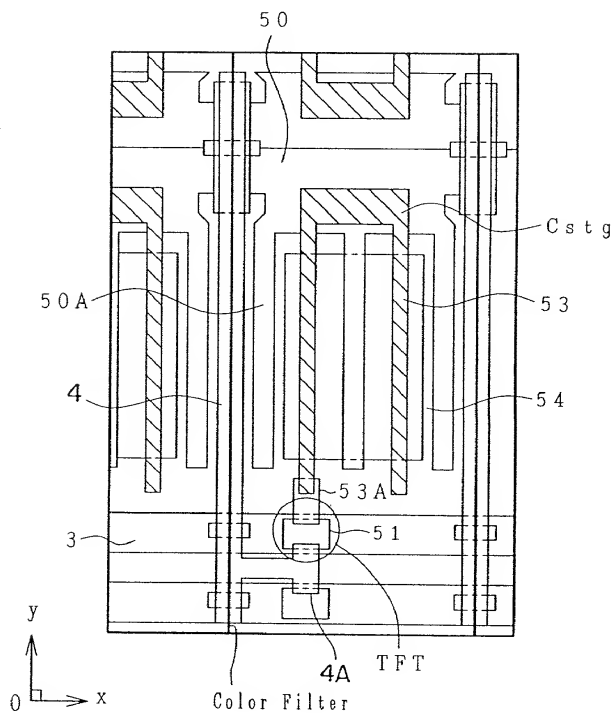

FIG. 4

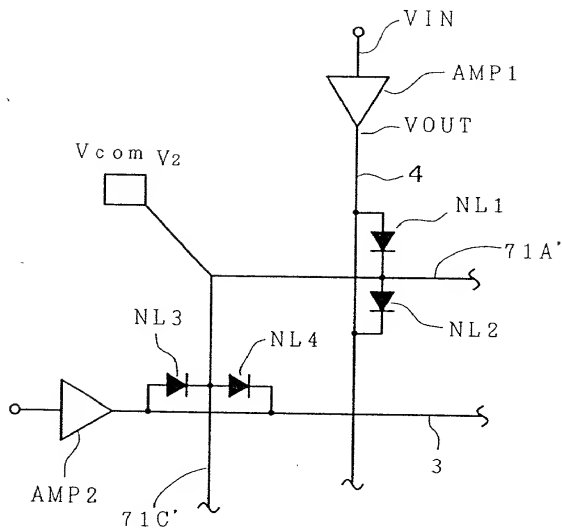

FIG. 5

